ORIGINAL RESEARCH

Open Access

⁶⁴Cu-DOTA-trastuzumab PET imaging and HER2 specificity of brain metastases in HER2-positive breast cancer patients

Hiroaki Kurihara^{1*}, Akinobu Hamada², Masayuki Yoshida³, Schuichi Shimma², Jun Hashimoto⁴, Kan Yonemori⁴, Hitomi Tani¹, Yasuji Miyakita⁵, Yousuke Kanayama⁶, Yasuhiro Wada⁶, Makoto Kodaira⁴, Mayu Yunokawa⁴, Harukaze Yamamoto⁴, Chikako Shimizu⁴, Kazuhiro Takahashi⁶, Yasuyoshi Watanabe⁶, Yasuhiro Fujiwara⁴ and Kenji Tamura⁴

Abstract

Background: The purpose of this study was to determine whether brain metastases from HER2-positive breast cancer could be detected noninvasively using positron emission tomography (PET) with ⁶⁴Cu-1,4,7, 10-tetraazacyclododecane-1,4,7,10-tetraacetic acid (DOTA)-trastuzumab.

Methods: PET was performed on five patients with brain metastases from HER2-positive breast cancer, at 24 or 48 h after the injection of approximately 130 MBq of the probe ⁶⁴Cu-DOTA-trastuzumab. Radioactivity in metastatic brain tumors was evaluated based on PET images in five patients. Autoradiography, immunohistochemistry (IHC), and liquid chromatography-tandem mass spectrometry (LC-MS/MS) analysis were performed in one surgical case to confirm HER2 specificity of ⁶⁴Cu-DOTA-trastuzumab.

Results: Metastatic brain lesions could be visualized by ⁶⁴Cu-DOTA-trastuzumab PET in all of five cases, which might indicated that trastuzumab passes through the blood-brain barrier (BBB). The HER2 specificity of ⁶⁴Cu-DOTA-trastuzumab was demonstrated in one patient by autoradiography, immunohistochemistry, and LC-MS/MS.

Conclusions: Cu-DOTA-trastuzumab PET could be a potential noninvasive procedure for serial identification of metastatic brain lesions in patients with HER2-positive breast cancer.

Trial registration: UMIN000004170

Keywords: HER2-positive breast cancer; Trastuzumab; PET; ⁶⁴Cu; Brain metastasis

Background

Many novel molecular targets for anticancer treatment have been discovered. Targeting of HER2 with the monoclonal antibody trastuzumab is a well-established therapeutic strategy for HER2-positive breast cancer in neoadjuvant [1], adjuvant [2], and metastatic settings [3]. Thus, it is important to examine HER2 expression in primary tumor and metastatic sites to determine whether anti-HER2 therapy is indicated.

Although HER2 expression is routinely determined using immunohistochemistry (IHC) or fluorescence *in situ*

* Correspondence: hikuriha@ncc.go.jp

¹Department of Diagnostic Radiology, National Cancer Center Hospital, 5-1-1 Tsukiji, Chuo-ku, Tokyo 104-0045, Japan

Full list of author information is available at the end of the article



hybridization (FISH) [4], technical problems can arise when lesions are not easily accessible by core needle biopsy [5]. In addition, HER2 expression can vary during the course of the disease [6] and even among tumor lesions in the same patient [7]. To overcome these problems, a novel molecular imaging technique using positron emission tomography (PET) with ¹²⁴I-, ⁸⁹Zr-, or ⁶⁴Cu-labeled antibodies has been studied for the noninvasive evaluation of HER2 expression [8-10].

In a previous study, we reported the production of ⁶⁴Culabeled trastuzumab, specifically ⁶⁴Cu-1,4,7,10-tetraazacyclododecane-1,4,7,10-tetraacetic acid (DOTA)-trastuzumab and that ⁶⁴Cu-DOTA-trastuzumab PET imaging could detect primary HER2-positive breast cancer and metastatic lesions [10]. This imaging technique can be used to serially

© 2015 Kurihara et al.; licensee Springer. This is an Open Access article distributed under the terms of the Creative Commons Attribution License (http://creativecommons.org/licenses/by/4.0), which permits unrestricted use, distribution, and reproduction in any medium, provided the original work is properly credited. monitor HER2 tumor status during HER2-targeting treatment and also to evaluate patients with metastatic brain tumors that are not easily accessible by core needle biopsy.

In this study, we demonstrated that ⁶⁴Cu-DOTA-trastuzumab PET imaging could visualize metastatic brain lesions and confirmed the HER2 specificity of ⁶⁴Cu-DOTA-trastuzumab by means of autoradiography, IHC, and liquid chromatography-tandem mass spectrometry (LC-MS/MS).

Methods

Patients

The patients included in this study had histologically confirmed invasive HER2-positive (IHC 3+ or FISH-positive) breast carcinoma with at least one site of measurable brain metastasis, Eastern Cooperative Oncology Group performance status (PS) of 0 to 1, adequate organ function (neutrophil count \geq 1,500/µL, platelet count \geq 75,000/µL, hemoglobin concentration \geq 9.0 g/dL, serum bilirubin \leq 1.5 mg/dL, AST and ALT \leq 100 IU/L, serum creatinine \leq 1.5 mg/dL, baseline left ventricular ejection fraction (LVEF) >60%) and were aged between 20 and 75 years. The main exclusion criteria were congestive heart failure, uncontrolled angina pectoris, arrhythmia, symptomatic infectious disease, severe bleeding, pulmonary fibrosis, obstructive bowel disease or severe diarrhea, and symptomatic peripheral or cardiac effusion.

Preparation of ⁶⁴Cu-DOTA-trastuzumab and PET/CT protocol

⁶⁴Cu-DOTA-trastuzumab was prepared as described previously [10]. Briefly, the ⁶⁴Ni (p, n) ⁶⁴Cu nuclear reaction was performed with 12-MeV proton irradiation using a small medical cyclotron (HM-12S, Sumitomo Heavy Industries Ltd., Tokyo, Japan). The beam current used was approximately 20 μ A (3 h). After purification of trastuzumab IgG (Herceptin°; Chugai Pharmaceutical Co., Ltd, Tokyo, Japan) by ultrafiltration (Amicon Ultra 0.5 mL 50 k) with phosphate-buffered saline (PBS), the trastuzumab in PBS was added to DOTA mono N-hydroxysuccinimide ester (Macrocyclics Inc., Dallas, TX, USA) and dissolved in water. After incubation at 40°C for 3 h, crude DOTAtrastuzumab was purified with PBS by using a PD-10 column. The PBS buffer, including DOTA-trastuzumab (100 µg, 0.7 nmol), was exchanged for a sodium acetate buffer (100 mM, pH 6.5) by filtration. ⁶⁴Cu-DOTA-trastuzumab was prepared by adding ⁶⁴CuCl₂ to the acetate buffer solution containing DOTA-trastuzumab and incubating the solution for 1 h at 40°C. The reaction mixture was sterilized by filtration through a 0.22-µm Millex GV filter (Merck Millipore, Billerica, MA, USA). The radiolabeling results revealed that the specific activity and radiochemical purity were approximately 350 GBq/µmol and 98%,

was obtained by a single radiosynthesis. PET/CT studies were performed at 1, 24, and 48 h after ⁶⁴Cu-DOTA-trastuzumab injection with a Discovery 600 (GE Healthcare, Pewaukee, WI, USA), as described previously [10]. PET image evaluation and quantification of the maximum single-voxel standardized uptake value (SUVmax) were performed using AW Volume Share 4.5 software (GE Healthcare). Regions of interest (ROIs) were delineated within the tumor on the PET/CT images, and the SUVmax was determined. For the background uptake, ROIs were placed within the opposite side of normal brain, and the SUVmax was measured.

Autoradiography, IHC, and LC-MS/MS

One patient (patient no. 5), who had a solitary brain metastasis in the left cerebellum and had planned to undergo surgery, agreed to participate in this study. ⁶⁴Cu-DOTAtrastuzumab injection was performed 1 day prior to PET imaging and subsequent surgical resection. A 20- μ m-thick frozen section was immediately prepared from the tumor specimen and used as a sample for autoradiography and IHC, and a 10- μ m-thick frozen section was prepared for LC-MS/MS analysis. The residual tissue was fixed and used for routine histopathological diagnosis.

For autoradiography, the frozen section was placed on an imaging plate (BAS IP SR 2025, GE healthcare) for 48 h at 4°C to detect the location of radioactivity in the specimen, and the exposed imaging plate then was read with a FLA 9000 laser scanner system (GE Healthcare). IHC staining was also performed on the cryosection adjacent to that used for autoradiography to assess the spatial distribution of ⁶⁴Cu-DOTA-trastuzumab. The HercepTest[™] kit (DAKO, Glostrup, Denmark) was used for detection of HER2-positive tumor cells. Digitization and registration of corresponding images from the autoradiogram and IHC were performed using a microcomputer system and ImageQuant TL Analysis Toolbox software (GE Healthcare).

To measure the exposure levels of trastuzumab in tumor and non-tumor tissue sites, the relative amount of complementarity-determining region (CDR) analyte was estimated by using a laser capture micro-dissection system (LCM; LMD7000, Leica, Buffalo Grove, IL, USA) and LC-MS/MS system (LC; Nexera HPLC system, Shimadzu, Chestnut Ridge, NY, USA; MS; QTRAP 4500, AB SCIEX, Framingham, MA, USA). The schematic structure of the trastuzumab antibody and the structural locations of the CDR and Fc receptor (FCR) are shown in Figure 1. In brief, the dehydrated tumor sections were stained with hematoxylin and eosin (HE). Individual tumor and nontumor regions were visually dissected using LCM. The captured tissues were dissolved in 8 M urea, and the amount of protein was analyzed by BCA protein assay kit

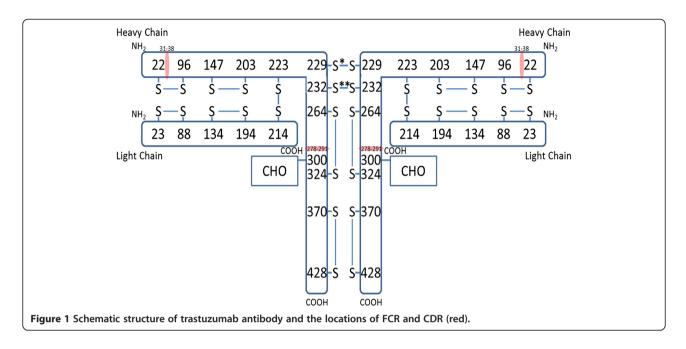

(Thermo Fisher Scientific Inc., Waltham, MA, USA). The crude solutions were treated with reduction by tris-(2-corboxyethyl)-phosphine hydrochloride, alkylation by iodoacetamide, and fragmentation by trypsin at 37°C for 12 h. The peptide-containing reaction mixtures were dissolved in 0.1% formic acid and used as samples for LC-MS/MS. Since the CDR in the trastuzumab heavy chain was digested as a specific peptide (DTYIHWVR, *m*/*z* 545.3 detected as a doubly charged ion), this peptide was set as the target analyte in LC-MS/MS (MRM mode, transition was 545.3 > 597.3).

General

All chemical reagents were obtained from commercial sources. This study was conducted according to a protocol approved by the institutional review board and independent ethics committee of the National Cancer Center Hospital. All patients signed a written informed consent form.

Results and discussion

Patient characteristics

Between December 2010 and November 2013, five patients were enrolled in the current study. The median age of the patients was 59 years. Histologically, tumors were invasive ductal breast carcinoma, of either the solid tubular or scirrhous type. Four patients had HER2positive tumors that were IHC 3+, whereas one patient had a HER2-positive tumor that was both IHC 2+ and FISH positive. One patient (patient no. 5) with a metastatic brain tumor underwent a 24-h PET imaging study, after which the tumor was surgically resected (Table 1). The mean and standard deviation of the administrated mass of 64 Cu-DOTA-trastuzumab was $74.4 \pm 6.8 \mu g$ (range, 67.8 to 80.6 μg). The mean administered activity was 141 ± 8 MBq (range, 133 to 148 MBq).

The administration of ⁶⁴Cu-DOTA-trastuzumab was well tolerated by all subjects. No infusion- or drugrelated adverse events were reported in any of the patients. No clinically important trends indicative of safety issues were noted in the laboratory parameters, vital signs, or electrocardiogram parameters.

PET imaging

In 5 patients, 20 metastatic brain lesions including 7 lesions larger than 1 cm diameter and 13 lesions smaller than 1 cm diameter were previously identified by CT or magnetic resonance imaging (MRI). In this study, all of the HER2positive brain lesions larger than 1 cm diameter could be seen on the ⁶⁴Cu-DOTA-trastuzumab PET scan at 24 and 48 h after injection. On the other hand, 10 of 13 metastatic brain tumors smaller than 1 cm diameter were not easily identified by 64Cu-DOTA-trastuzumab PET imaging (Table 1). Typical images of the lesions that could be detected by both MRI and 64Cu-DOTA-trastuzumab PET, and the lesion that could not be identified by ⁶⁴Cu-DOTAtrastuzumab PET were demonstrated in Figure 2 (white arrow and red arrow). The limited spatial resolution of PET leads to partial volume effects and, consequently, to limited signal recovery for SUVmax, which is affected for small structures. This could be one of the explanations why tumors smaller than 1 cm diameter were not identified by ⁶⁴Cu-DOTA-trastuzumab PET. The location, SUVmax, background uptake, and TNR of each lesion visualized by ⁶⁴Cu-DOTA-trastuzumab PET are summarized in Table 2.

Number	Age (y)	Histology	IHC	History of trastuzumab treatment	Number of lesions (φ <1 cm) detected by MRI/CT/ ⁶⁴ Cu	Number of lesions (φ >1 cm) detected by MRI/CT/ ⁶⁴ Cu
1	73	IDC-st	3+	Weekly	2/0/0	4/4/4
2	75	IDC-sc	3+	Weekly	0/0/0	1/0/1
3	65	IDC-sc	3+	Weekly	8/0/2	0/0/0
4	54	IDC-sc	3+	Tri-weekly	3/0/1	1/1/1
5	61	IDC-sc	3+	Weekly	0/0/0	1/1/1

Table 1 Patient characteristics

y, years; IDC-st, invasive ductal carcinoma-solid tubular; IDC-sc, invasive ductal carcinoma-scirrhous; ⁶⁴Cu, ⁶⁴Cu-DOTA-trastuzumab PET; Weekly, 2 mg/kg/week; Tri-weekly, 8 mg/kg/3 week.

Brain tumor accumulation of 64 Cu-DOTA-trastuzumab was higher at 48 h than at 24 h after injection in four cases. In the other one case, 64 Cu-DOTA-trastuzumab PET imaging at 48 h after injection was not carried out because of surgical resection. Since non-specific background uptakes in corresponding normal brain tissues were very low, tumor-to-normal tissue count ratios (TNR) were high (Table 2), resulting in good contrast for detecting brain metastases. The average TNR values at 24 h and 48 h were 6.7 ± 2.1 and 9.8 ± 3.3, respectively.

The balance between the uptake in the tumor, blood clearance of injected ⁶⁴Cu-DOTA-trastuzumab, and the radioactive decay of ⁶⁴Cu indicate the plausible imaging time of 48 h after the injection. Compared to an optimal imaging time of 4 to 5 days after ⁸⁹Zr-trastuzumab injection [9], imaging time of 48 h after ⁶⁴Cu-DOTA-trastuzumab injection seems to be more acceptable in clinical practice. Because of its relatively longer half-life, ⁸⁹Zn-trastuzumab provides clearer images as the patient can be imaged at longer time points; however, it induces higher radiation exposure. On the other hand, the shorter half-life of ⁶⁴Cu induces lower radiation exposure; however, it

provides images with non-specific activity in the blood [10]. One possible approach to decrease the high uptake of the probe by the liver could be to use cold trastuzumab with ⁶⁴Cu-DOTA-trastuzumab injection. However, adequate interval from pre-dosing of the cold trastuzumab should be determined in the future study.

HER2 specificity of ⁶⁴Cu-DOTA-trastuzumab in a human subject

In patient no. 5, a metastatic brain tumor of 2.8×3.1 cm was visualized by ⁶⁴Cu-DOTA-trastuzumab PET imaging at 24 h after injection (Figure 2). PET imaging was not performed at 48 h after injection in this case because of the scheduled surgical operation. An autoradiogram of the frozen section prepared from the removed brain tumor specimen revealed high accumulation in the area where HER2-positive cells were seen by IHC (Figure 3), confirming the HER2 specificity of ⁶⁴Cu-DOTA-trastuzumab PET imaging in a human subject.

For LC-MS/MS analysis, the tumor and non-tumor areas were dissected by LCM (Figure 4A). The non-tumor area consisted mainly of necrotic tissue. The protein

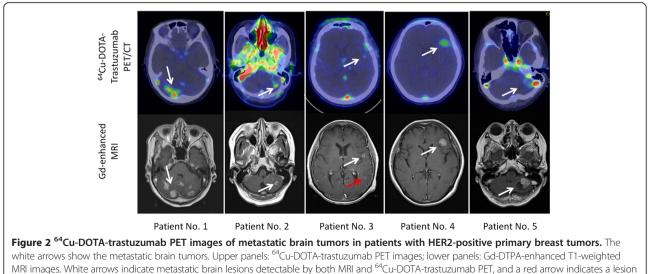

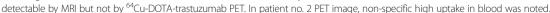

 Table 2 Accumulation of ⁶⁴Cu-DOTA-trastuzumab in brain

 tumor

Patient	Lesion number	Location	SUVmax (tumor/BG)		TNR	
number			24 h	48 h	24 h	48 h
1	1	Rt-cerebellum	1.4/0.2	2.1/0.2	9.3	12.5
	2	Rt-cerebellum	1.3/0.2	2.1/0.2	8.7	12.4
	3	Vermis	1.4/0.2	2.1/0.2	9.1	12.4
	4	Lt-cerebellum	1.1/0.2	1.6/0.2	7.1	11.8
2	5	Lt-cerebellum	1.2/0.1	2.1/0.2	8.2	12.2
3	6	Lt-frontal	0.7/0.2	1.0/0.2	4.1	5.5
	7	Lt-frontal	0.6/0.2	0.7/0.2	3.3	4.1
4	8	Lt-frontal	0.9/0.2	1.6/0.2	5.8	9.2
	9	Rt-cerebellum	0.8/0.2	1.2/0.2	5.1	7.8
5	10	Lt-cerebellum	1.1/0.2	NA/NA	6.1	NA

⁶⁴Cu-DOTA-trastuzumab PET imaging at 48 h after injection was not carried out because of surgical resection.

BG, background; NA, inpatient no. 5.

contents in the tumor and non-tumor areas were 26 μ g and 21 μ g by BCA assay, respectively. The analyte peak area of CDR in the tumor area was significantly higher than that in the non-tumor area. The CDR analyte count ratio for tumor versus non-tumor areas was calculated to be 11:1 (Figure 4B).

This study accumulated safety data and demonstrated clinical cases of brain metastases visualized by ⁶⁴Cu-

DOTA-trastuzumab PET imaging. We confirmed the HER2 specificity of ⁶⁴Cu-DOTA-trastuzumab by auto-radiography, IHC, and LC-MS/MS in one case of meta-static brain tumor resection.

In clinical settings, it is not possible to obtain metastatic brain tissue samples without surgery. However, brain metastasis is documented in 10% to 16% of patients with metastatic breast cancer during the course of their disease [11,12] and in 40% of patients during the course of herceptin treatment [13]. The IHC profiles of metastatic brain tumors from breast cancer have been reported to differ from the primary site in a certain frequency [14]. Some cases of HER2-positive breast cancer may have HER2-negative brain metastasis, and the converse is also true. Furthermore, since brain metastases generally occur late in the course of metastatic breast cancer, one result of the improving overall survival rate in these patients is that the incidence of brain metastasis will likely increase [15]. Knowing the HER2 status of a metastatic brain tumor would assist in identifying the best additional systemic treatment. ⁶⁴Cu-DOTA-trastuzumab PET imaging is a potential solution for noninvasively and serially evaluating brain tumor HER2 status.

Although it is generally considered that trastuzumab poorly penetrates the blood-brain barrier (BBB), we were able to visualize brain lesions in this study. Therapeutic antibodies such as trastuzumab are thought to be too large

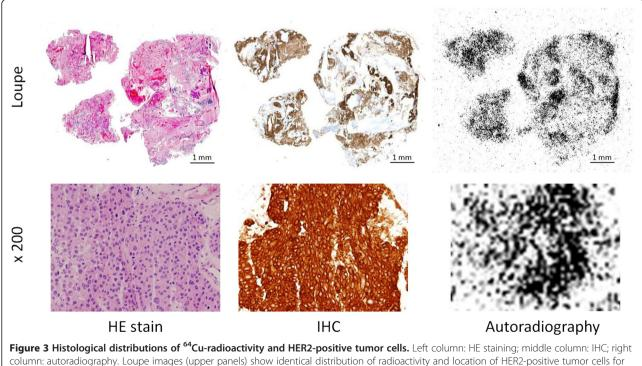

Figure 3 Histological distributions of "Cu-radioactivity and HER2-positive tumor cells. Left column: HE staining; middle column: HC; right column: autoradiography. Loupe images (upper panels) show identical distribution of radioactivity and location of HER2-positive tumor cells for HE stain, IHC, and autoradiography samples. Magnified images (lower panels, ×200) confirmed the radioactivity and HER2-positive status of tumor cells.

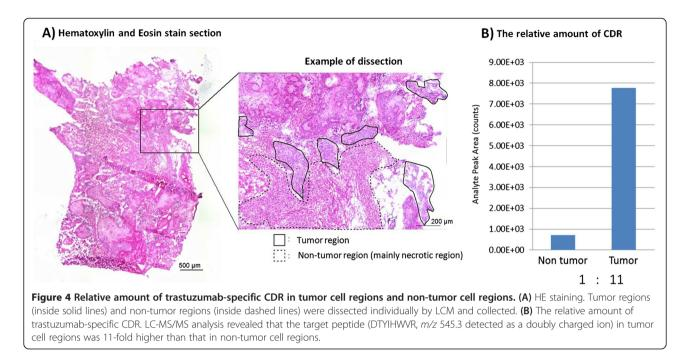

or hydrophilic to cross the BBB [16,17]. In addition, penetration of the tumor by monoclonal antibodies may be hindered by increased intratumoral interstitial pressure [18-20]. In this study, however, high CNS penetration of ⁶⁴Cu-DOTA-trastuzumab was demonstrated by LC-MS/ MS with an 11-fold higher CDR analyte count in the tumor cell region than the non-tumor cell region and by PET imaging with a TNR of 5 to 12 at 48 h after injection. Another study using ⁸⁹Zr-trastuzumab PET imaging also demonstrated CNS penetration in patients with metastatic brain tumors, with an 18-fold higher uptake in brain tumors than in normal brain tissue at 4 to 7 days after injection [9]. Some researchers have reported that this increased penetration is likely due to disruption or compromise of the BBB at the site of brain metastasis by the metastatic tumor itself or by cancer therapies such as radiotherapy [21,22], though one report suggested that the BBB in HER2-positive tumors was disrupted less than in triple-negative or basal-type breast cancer [23]. Another potential mechanism for transporting trastuzumab across the BBB is the FCR for immunoglobulin G, which expressed on vessels in the brain [24]. However, further studies are needed to clarify the mechanisms involved in transportation across the BBB in tumor sites.

PET imaging with ⁶⁴Cu-DOTA-trastuzumab has the potential to characterize HER2 status using a potent quantitative biomarker that can predict the biological effect of anti-HER2 antibodies. This information might help clinicians determine the optimal HER2 inhibitor therapy for each individual. In this study there was high accumulation in the normal liver. The SUVmax in the liver at 24 h and 48 h post-injection ranged 5.1 to 8.2

and 5.2 to 8.0, respectively, which may interrupt to detect occult liver metastasis. The high accumulation in normal liver is likely due to high expression of FCR on liver sinusoidal endothelial cell [25]. Another research group reported that 50 mg of trastuzumab reduced liver uptake of ⁶⁴Cu-DOTA-trastuzumab in HER2-positive metastatic breast cancer [26]. These findings demonstrate that ⁶⁴Cu-DOTA-trastuzumab PET/CT might be applicable not only for breast cancer, but for other kinds of HER2-positive malignancies as well.

In this study, HER2 specificity of ⁶⁴Cu-DOTA-trastuzumab was demonstrated for one case. The HER2positive status of the tumor was confirmed by IHC, high radioactivity was shown in the area of HER2-positive tumor cells by autoradiography, LC-MS/MS revealed an 11-fold higher trastuzumab CDR amount in the tumor cell region than in the non-tumor region, and the average TNR of ⁶⁴Cu-DOTA-trastuzumab PET imaging at 48 h was 9.8 ± 3.3 . These results strongly suggest the HER2 specificity of ⁶⁴Cu-DOTA-trastuzumab imaging. However, for the other four cases, we could not confirm the HER2 status of metastatic brain tumors because they did not undergo surgery. This is a potential weakness of our study, but in general, it is difficult to sample metastatic brain tumors by surgical operation because patients with HER2-positive breast cancer and metastatic brain tumors are usually treated with systemic chemotherapy. To confirm HER2 specificity of ⁶⁴Cu-DOTAtrastuzumab PET imaging in humans, more cases of both HER2-positive and HER2-negative tumors are required, along with further study comparing the results of PET imaging with HER2 status.

Conclusions

⁶⁴Cu-DOTA-trastuzumab PET imaging was safe and feasible for outpatients. This technique can be used to visualize metastatic brain lesions in HER2-positive breast cancer patients. HER2 specificity of ⁶⁴Cu-DOTA-trastuzumab was demonstrated in a surgical resection case by means of autoradiography, IHC, and LC-MS/MS. To evaluate, ⁶⁴Cu-DOTA-trastuzumab is a promising candidate for the noninvasive and serial evaluation of HER2 status in metastatic brain tumors.

Abbreviations

BBB: blood-brain barrier; CDR: complementarity-determining region; DOTA: 1,4,7,10-tetraazacyclododecane-1,4,7,10-tetraacetic acid; FCR: Fc receptor; FISH: fluorescence *in situ* hybridization; HE: hematoxylin and eosin; IHC: immunohistochemistry; LCM: laser capture micro-dissection system; LC-MS/MS: liquid chromatography-tandem mass spectrometry; LVEF: left ventricular ejection fraction; MRI: magnetic resonance imaging; PET: positron emission tomography; PS: Eastern Cooperative Oncology Group performance status; ROIs: regions of interest; SUVmax: maximum single-voxel standardized uptake value; TNR: tumor-to-normal tissue count ratios.

Competing interests

The authors declare that they have no competing interests.

Authors' contributions

HK, chief of the Nuclear Medicine Group and Cyclotron Facility, did the quality control of radiopharmaceuticals, management of PET/CT study, analysis and interpretation of data, and decision making. AH did the management of LCM and LC-MS/MS studies, analysis, and interpretation of data. MYo did the preparation of specimens, immunohistochemical staining, and pathological diagnosis of biopsy tissue. SS managed the LCM and LC-MS/MS studies. JH, MK, MYu, and HY managed the registration of cases. KY performed the management of the study, registration of cases, analysis and interpretation of data, and decision making. HT did the management of PET/CT study. YM performed the brain tumor removal. YK did the evaluation of safety of trastuzumab imaging and writing of the manuscript. YWad did the optimization of PET scan parameters, evaluation of image quality, and writing of the manuscript. CS performed the core needle biopsy. KaT completed the management and execution of GMP-grade production and delivery of final products and did the writing of the manuscript. YWat completed the planning of the project and writing of the manuscript. YF managed the internal medicine cases. KeT managed the entire study, registration of cases, analysis and interpretation of data, and decision making. All authors read and approved the final manuscript.

Acknowledgements

The authors thank Mr. Yuzuru Kono, Mr. Kenta Hiroi, and Mr. Natsuki Honda for their technical support. The authors thank Mr. Takayuki Namma and the staff of Sumitomo Heavy Industries for supporting ⁶⁴Cu-DOTA-trastuzumab production, and Mr. Akira Hirayama and the staff of GE Healthcare for optimizing PET/CT scan. We also thank Ms. Nao Nakamura and Ms. Rumi Koyama for secretarial support during this study. Finally, we thank all the study participants and patients who provided tissue samples for the Japan Advanced Molecular Imaging Program (JAMP) from the Ministry of Education, Culture, Sports, Science and Technology (MEXT), Japanese Government [10103935 to KT].

Author details

¹Department of Diagnostic Radiology, National Cancer Center Hospital, 5-1-1 Tsukiji, Chuo-ku, Tokyo 104-0045, Japan. ²Department of Clinical Pharmacology Group for Translational Research Support Core, National Cancer Center Research Institute, Tokyo, Japan. ³Department of Pathology and Clinical Laboratories, National Cancer Center Hospital, Tokyo, Japan. ⁴Department of Breast and Medical Oncology, National Cancer Center Hospital, Tokyo, Japan. ⁵Department of Neurosurgery, National Cancer Center Hospital, Tokyo, Japan. ⁶RIKEN Center for Life Science Technologies, Hyogo, Japan.

Received: 24 October 2014 Accepted: 5 January 2015 Published online: 12 March 2015

References

- Buzdar AU, Ibrahim NK, Francis D, Booser DJ, Thomas ES, Theriault RL, et al. Significantly higher pathologic complete remission rate after neoadjuvant therapy with trastuzumab, paclitaxel, and epirubicin chemotherapy: results of a randomized trial in human epidermal growth factor receptor 2–positive operable breast cancer. J Clin Oncol. 2005;23:3676–85.
- Romond EH, Perez EA, Bryant J, Suman VJ, Geyer Jr CE, Davidson NE, et al. Trastuzumab plus adjuvant chemotherapy for operable HER2-positive breast cancer. N Engl J Med. 2005;353:1673–84.
- Tripathy D, Slamon DJ, Cobleigh M, Arnold A, Saleh M, Mortimer JE, et al. Safety of treatment of metastatic breast cancer with trastuzumab beyond disease progression. J Clin Oncol. 2004;22:1063–70.
- Sauter G, Lee J, Bartlett JM, Slamon DJ, Press MF. Guidelines for human epidermal growth factor receptor 2 testing: biologic and methodologic considerations. J Clin Oncol. 2009;27:1323–33.
- Lebeau A, Turzynski A, Braun S, Behrhof W, Fleige B, Schmitt WD, et al. Reliability of human epidermal growth factor receptor 2 immunohistochemistry in breast core needle biopsies. J Clin Oncol. 2010;28:3264–70.
- Xiao C, Gong Y, Han EY, Gonzalez-Angulo AM, Sneige N. Stability of HER2-positive status in breast carcinoma: a comparison between primary and paired metastatic tumors with regard to the possible impact of intervening trastuzumab treatment. Ann Oncol. 2011;22:1547–53.
- Houssami N, Macaskill P, Balleine RL, Bilous M, Pegram MD. HER2 discordance between primary breast cancer and its paired metastasis: tumor biology or test artifact? Insights through meta-analysis. Breast Cancer Res Treat. 2011;129:659–74.
- Robinson MK, Doss M, Shaller C, Narayanan D, Marks JD, Adler LP, et al. Quantitative immuno-positron emission tomography imaging of HER2-positive tumor xenografts with an iodine-124 labeled anti- HER2 diabody. Cancer Res. 2005;65:1471–8.
- Dijkers EC, Oude Munnink TH, Kosterink JG, Brouwers AH, Jager PL, de Jong JR, et al. Biodistribution of ⁸⁹Zr-trastuzumab and PET imaging of HER2-positive lesions in patients with metastatic breast cancer. Clin Pharmacol Ther. 2010;87:586–92.
- Tamura K, Kurihara H, Yonemori K, Tsuda H, Suzuki J, Kono Y, et al. ⁶⁴Cu-DOTA-trastuzumab PET imaging in patients with HER2-positive breast cancer. J Nucl Med. 2013;54:1869–75.
- Miller KD, Weathers T, Haney LG, Timmerman R, Dickler M, Shen J, et al. Occult central nervous system involvement in patients with metastatic breast cancer: prevalence, predictive factors and impact on overall survival. Ann Oncol. 2003;14:1072–7.
- 12. Lin NU, Bellon JR, Winer EP. CNS metastases in breast cancer. J Clin Oncol. 2004;22:3608–17.
- Ono M, Ando M, Yunokawa M, Nakano E, Yonemori K, Matsumoto K, et al. Brain metastases in patients who receive trastuzumab-containing chemotherapy for HER2-overexpressing metastatic breast cancer. Int J Clin Oncol. 2009;14:48–52.
- Yonemori K, Tsuta K, Shimizu C, Hatanaka Y, Hashizume K, Ono M, et al. Immunohistochemical profiles of brain metastases from breast cancer. J Neurooncol. 2008;90:223–8.
- Leyland-Jones B. Human epidermal growth factor receptor 2-positive breast cancer and central nervous system metastases. J Clin Oncol. 2009;27:5278–86.
- Steeg PS, Camphausen KA, Smith QR. Brain metastases as preventive and therapeutic targets. Nat Rev Cancer. 2011;11:352–63.
- 17. Eichler AF, Loeffler JS. Multidisciplinary management of brain metastases. Oncologist. 2007;12:884–98.
- 18. Jain RK. Physiological barriers to delivery of monoclonal antibodies and other macromolecules in tumors. Cancer Res. 1990;50 Suppl 3:814–9.
- Weinstein JN, Eger RR, Covell DG, Black CD, Mulshine J, Carrasquillo JA, et al. The pharmacology of monoclonal antibodies. Ann NY Acad Sci. 1987;507:199–210.
- Fujimori K, Covell DG, Fletcher JE, Weinstein JN. A modeling analysis of monoclonal antibody percolation through tumors: a binding-site barrier. J Nucl Med. 1990;31:1191–8.

- Stemmler HJ, Schmitt M, Willems A, Bernhard H, Harbeck N, Heinemann V. Ratio of trastuzumab levels in serum and cerebrospinal fluid is altered in HER2-positive breast cancer patients with brain metastases and impairment of blood–brain barrier. Anticancer Drugs. 2007;18:23–8.
- Mehta Al, Brufsky AM, Sampson JH. Therapeutic approaches for HER2-positive brain metastases: circumventing the blood-brain barrier. Cancer Treat Rev. 2013;39:261–9.
- Yonemori K, Tsuta K, Ono M, Shimizu C, Hirakawa A, Hasegawa T, et al. Disruption of the blood brain barrier by brain metastases of triple-negative and basal-type breast cancer but not HER2/neu-positive breast cancer. Cancer. 2010;116:302–8.
- 24. Lampson LA. Monoclonal antibodies in neuro-oncology: getting past the blood–brain barrier. MAbs. 2011;3:153–60.
- Muro H, Shirasawa H, Maeda M, Nakamura S. Fc receptors of liver sinusoidal endothelium in normal rats and humans. A histologic study with soluble immune complexes. Gastroenterology. 1987;93:1078–85.
- Mortimer JE, Bading JR, Colcher DM, Conti PS, Frankel PH, Carroll MI, et al. Functional imaging of human epidermal growth factor receptor 2–positive metastatic breast cancer using ⁶⁴Cu-DOTA-trastuzumab PET. J Nucl Med. 2014;55:23–9.

Submit your manuscript to a SpringerOpen[™] journal and benefit from:

- Convenient online submission
- ► Rigorous peer review
- Immediate publication on acceptance
- Open access: articles freely available online
- ► High visibility within the field
- ► Retaining the copyright to your article

Submit your next manuscript at ► springeropen.com