

ORIGINAL RESEARCH

Open Access

# Does PRRT with standard activities of $^{177}\text{Lu}$ -octreotate really achieve relevant somatostatin receptor saturation in target tumor lesions?: insights from intra-therapeutic receptor imaging in patients with metastatic gastroenteropancreatic neuroendocrine tumors

Amir Sabet<sup>1</sup>, James Nagarajah<sup>2</sup>, Ahmet Semih Dogan<sup>1</sup>, Hans-Jürgen Biersack<sup>1</sup>, Amin Sabet<sup>1</sup>, Stefan Guhlke<sup>1</sup> and Samer Ezziddin<sup>1\*</sup>

## Abstract

**Background:** Peptide receptor radionuclide therapy (PRRT) with  $^{177}\text{Lu}$ -[DOTA<sup>0</sup>,Tyr<sup>3</sup>]octreotate ( $^{177}\text{Lu}$ -octreotate) is generally performed using a fixed activity of 7.4 GBq (200 mCi) per course bound to 180 to 300  $\mu\text{g}$  of the peptide. While this single activity may lead to suboptimal radiation doses in neuroendocrine tumors (NET) with advanced or bulky disease, dose escalation has been withheld due to concerns on potential tumor somatostatin receptor saturation with reduced efficacy of the added activity. *In vivo* saturation effects during standard-dose PRRT based on quantification of pre- and intra-therapeutic  $^{68}\text{Ga}$ -DOTATOC positron emission tomography (PET) imaging might guide potential dose escalation.

**Methods:** Five patients with metastatic NET of the pancreas underwent  $^{68}\text{Ga}$ -DOTATOC PET/CT before and directly after standard-dose PRRT with  $^{177}\text{Lu}$ -octreotate. In each patient, four target tumor lesions, normal liver parenchyma, and the spleen were evaluated and the ratios of  $\text{SUV}_{\text{max}}$  of the target lesions to liver ( $\text{SUV}_{\text{T/L}}$ ) and spleen ( $\text{SUV}_{\text{T/S}}$ ) were calculated; paired Student's *t* test was performed with  $p < 0.05$  for pre-/intra-PRRT comparisons.

**Results:** The mean intra-therapeutic tumor  $\text{SUV}_{\text{max}}$  showed no significant change (per-lesion paired *t* test) compared to pretreatment values ( $-9.1\%$ ,  $p = 0.226$ ). In contrast, the  $\text{SUV}_{\text{max}}$  of the normal liver parenchyma and spleen were significantly lower directly after infusion of 7.4 GBq  $^{177}\text{Lu}$ -octreotate. Consequently,  $\text{SUV}_{\text{T/L}}$  and  $\text{SUV}_{\text{T/S}}$  increased significantly from pretreatment to intra-therapeutic examination:  $\text{SUV}_{\text{T/L}}$  ( $p < 0.001$ ) from  $2.8 \pm 1.3$  (1.3 to 5.8) to  $4.7 \pm 3.0$  (2.1 to 12.7) and  $\text{SUV}_{\text{T/S}}$  ( $p < 0.001$ ) from  $1.2 \pm 0.7$  (0.4 to 3.0) to  $3.5 \pm 1.5$  (1.6 to 7.9).

**Conclusions:** This small retrospective study provides preliminary evidence for the absence of relevant *in vivo* saturation of somatostatin receptor subtype 2 (sst2) in tumor lesions during PRRT with standard activities of  $^{177}\text{Lu}$ -octreotate in contrast to normal tissue (liver, spleen) showing limited receptor capacity. After being confirmed by larger series, this observation will have significant implications for PRRT: (1) Higher activities of  $^{177}\text{Lu}$ -octreotate might be considered feasible in patients with high tumor disease burden or clinical need for remission, and (2) striving to reduce the amount of peptide used in standard preparations of  $^{177}\text{Lu}$ -octreotate appears futile.

\* Correspondence: [samer.ezziddin@ukb.uni-bonn.de](mailto:samer.ezziddin@ukb.uni-bonn.de)

<sup>1</sup>Department of Nuclear Medicine, University Hospital, Sigmund-Freud-Str. 25, Bonn 53105, Germany

Full list of author information is available at the end of the article

## Background

Neuroendocrine tumors (NET) commonly overexpress somatostatin receptors, in particular the subtype 2 (sst2), which are targeted for tumor-directed imaging and therapy [1-4].  $^{68}\text{Ga}$ -labeled somatostatin analogues with high affinity to sst2 such as  $^{68}\text{Ga}$ -DOTA-D-Phe<sup>1</sup>-Tyr<sup>3</sup>-octreotate or  $^{68}\text{Ga}$ -DOTA-D-Phe<sup>1</sup>-Tyr<sup>3</sup>-octreotide are widely used for positron emission tomography (PET) imaging of NET [5-7]. The same sst2 ligands coupled to  $\beta$ -emitters  $^{90}\text{Y}$  or  $^{177}\text{Lu}$  are successfully utilized for targeted radionuclide therapy, peptide receptor radionuclide therapy (PRRT) comprising a well-established, effective systemic treatment modality in patients with inoperable, metastatic gastroenteropancreatic NET (GEP NET) [8-11].

Standard PRRT with  $^{177}\text{Lu}$ -[DOTA<sup>0</sup>,Tyr<sup>3</sup>]octreotate ( $^{177}\text{Lu}$ -octreotate) is performed with administration of a fixed activity of 7.4 GBq (200 mCi) per course [12-15]. This amount of activity is usually bound to 180 to 300  $\mu\text{g}$  of the peptide with the chelator DOTA, [DOTA<sup>0</sup>,Tyr<sup>3</sup>]octreotate. One argument against dose escalation has been the concern on receptor saturation effects in the tumor lesions leading to reduced uptake and efficacy of the added activity [12,16-18]. This assumption has left PRRT with  $^{177}\text{Lu}$ -octreotate with an upper limit of activity per cycle of 7.4 GBq that until date has not been challenged; to the best of our knowledge, there are no reports of treatment with higher activities. However, it can be expected that this will lead to suboptimal treatment in some patients with more advanced/bulky tumor disease and a clinical need for tumor remission. The objective of this retrospective study was to investigate potential *in vivo* saturation of somatostatin receptors observed during standard PRRT according to quantification of intra-treatment PET studies.

## Methods

### Patients

The local committee on ethics approved this retrospective study, and all subjects had provided prior written informed consent. Pre- and post-treatment  $^{68}\text{Ga}$ -DOTATOC PET/CT images of five patients (three women and two men; age range, 47 to 79 years) with histologically confirmed, unresectable, metastatic NET of the pancreas (P-NET) who underwent one cycle of PRRT with  $^{177}\text{Lu}$ -octreotate between 2011 and 2012 were studied. All patients fulfilled the general inclusion criteria for PRRT including sufficient tumor uptake (i.e.,  $\geq$ normal liver uptake) on baseline receptor imaging ( $^{68}\text{Ga}$ -DOTATOC PET/CT) [19-21].

### PRRT

PRRT was performed with 7.4 GBq (200 mCi)  $^{177}\text{Lu}$ -octreotate administered in 30 min according to the standard protocol from Rotterdam. The  $^{177}\text{Lu}$  (IDB Holland, Baarle-Nassau, Netherlands) had a specific activity in the approximate range of 100 to 160 GBq/ $\mu\text{mol}$  at the time of

administration. The peptide labeling [22,23] was performed such that an apparent specific activity of about 54 GBq/ $\mu\text{mol}$  (ratio of activity to the total amount of peptide) was obtained. Positively charged amino acids were coadministered for nephroprotection [12,24] (lysine 2.5% and arginine 2.5% in 1 L 0.9% NaCl; infusion of 250 mL/h).

### Somatostatin receptor PET imaging

DOTATOC was labeled with  $^{68}\text{Ga}$  eluted from an in-house  $^{68}\text{Ge}/^{68}\text{Ga}$  generator following the procedure described by Zheronosekov et al. [25]. All patients underwent pretreatment as well as intra-therapeutic  $^{68}\text{Ga}$ -DOTATOC PET/CT: Pretreatment PET/CT was performed 1 to 3 days before PRRT and intra-therapeutic PET/CT during PRRT, with PET tracer injection 30 min after the start of the treatment infusion. To minimize the interfering effects of the time lag between treatment administration and PET tracer injection on quantitative analysis of intra-therapeutic images,  $^{68}\text{Ga}$ -DOTATOC was injected on the treatment ward without delay; the time interval between the end of  $^{177}\text{Lu}$ -octreotate infusion and  $^{68}\text{Ga}$ -DOTATOC injection for intra-therapeutic PET was  $<1$  min. The scans were acquired from the base of the skull to the upper thighs (five to seven bed positions) 30 min after the injection of 200 MBq  $^{68}\text{Ga}$ -DOTATOC. The hybrid PET/CT scanner (Biograph 2, Siemens Medical Solutions Inc., Hoffman Estates, IL, USA) consisted of a dual-detector helical CT and a high-resolution PET scanner with a 16.2-cm axial field of view and a lutetium oxyorthosilicate (LSO) crystal detector (6.45  $\times$  6.45  $\times$  25 mm). CT was performed for attenuation correction and anatomical localization using the following parameters: 60 mAs, 130 kV, 0.8 s/tube rotation, slice thickness 5 mm, slice width 5 mm, and table feed 8 mm/s. Immediately following the CT image acquisition, PET data were acquired for 5 min per bed position. The coincidence time resolution was 500 ps with a coincidence window of 4.5 ns. The sensitivity was 5.7 cps/kBq at 400 keV. The attenuation-corrected PET data were reconstructed using a standardized ordered-subset expectation maximization (OSEM) iterative reconstruction with two iterations and eight subsets and a 5-mm Gaussian filter.

### Image analysis and statistical methods

The standardized uptake value (SUV) was determined as a measure of DOTATOC uptake. In each patient, three liver metastases with unimpaired delineation from other sources of tracer accumulation along with the primary tumor or an extrahepatic metastasis if the primary was resected were selected as target lesions, and normal liver parenchyma as well as the spleen (if not affected by tumor infiltration) as background control. Irregular regions of interest with a threshold of 50% of the SUV<sub>max</sub> were drawn and the respective SUVs were recorded. In

order to normalize tumor SUVs, the ratios of  $SUV_{max}$  of the target lesions to maximal hepatic uptake ( $SUV_{T/L}$ ) and maximal splenic uptake ( $SUV_{T/S}$ ) were calculated in pre- and post-treatment  $^{68}\text{Ga}$ -DOTATOC PET/CT images. Paired Student's *t* test was performed with a significance level of  $p < 0.05$  to examine the changes in receptor status after administration of  $^{177}\text{Lu}$ -octreotate. The statistical software package SPSS (version 20, SPSS Inc., Chicago, IL, USA) was used to analyze the data.

## Results

In each of the five patients, four target tumor lesions, one normal liver region, and the spleen were evaluated. The mean  $SUV_{max}$  before therapeutic administration of  $^{177}\text{Lu}$ -octreotate was  $22.5 \pm 8.5$  (range, 9.7 to 38.0) in the tumor lesions,  $8.5 \pm 2.5$  (range, 6.5 to 11.6) in the normal liver parenchyma, and  $21.4 \pm 8.9$  (range 11.4 to 31.7) in the spleen (Table 1). The highest intra-individual variation of  $SUV_{max}$  in the tumor lesions at baseline was  $8.8 \pm 5.7$  (range 2.6 to 15.9).

Directly after therapeutic infusion of 7.4 GBq  $^{177}\text{Lu}$ -octreotate, the mean 'intra-therapeutic' tumor  $SUV_{max}$  of injected  $^{68}\text{Ga}$ -DOTATOC was  $20.0 \pm 10.4$  (range, 7.6 to 50.7), showing no significant change on per-lesion comparison (-9.1%; paired *t* test,  $p = 0.226$ ). In contrast, the intra-therapeutic  $SUV_{max}$  of the normal liver parenchyma ( $4.8 \pm 2.0$ ; range, 2.3 to 7.5) and the spleen ( $5.6 \pm 0.8$ ; range, 4.7 to 6.4) were significantly lower compared to pretreatment values ( $p = 0.016$  and  $p = 0.015$ , respectively). Consequently, the tumor-to-nontumor ratios ( $SUV_{T/L}$  and  $SUV_{T/S}$ ) increased significantly from pretreatment to intra-therapeutic assessment:  $SUV_{T/L}$  ( $p < 0.001$ ) from  $2.8 \pm 1.3$  (1.3 to 5.8) to  $4.7 \pm 3.0$  (2.1 to 12.7) and  $SUV_{T/S}$  ( $p < 0.001$ ) from  $1.2 \pm 0.7$  (0.4 to 3.0) to  $3.5 \pm 1.5$  (1.6 to 7.9). Figures 1 and 2 illustrate the mean change of  $SUV_{T/L}$  and  $SUV_{T/S}$  in each patient and in a sample patient, respectively.

**Table 1 SUV parameters of  $^{68}\text{Ga}$ -DOTATOC PET imaging before and directly after administration of PRRT with 7.4 GBq  $^{177}\text{Lu}$ -octreotate**

	$SUV_{max}$ (mean $\pm$ SD)		<i>p</i> value <sup>a</sup>
	Pretreatment	Intra-therapeutic	
Tumor lesions	$22.5 \pm 8.5$	$20.0 \pm 10.4$	0.226
Normal liver	$8.5 \pm 2.5$	$4.8 \pm 2.0$	0.016
Spleen	$21.4 \pm 8.9$	$5.6 \pm 0.8$	0.015
SUV ratio			
Tumor-to-liver	$2.8 \pm 1.3$	$4.7 \pm 3.0$	<0.001
Tumor-to-spleen	$1.2 \pm 0.7$	$3.5 \pm 1.5$	<0.001

<sup>a</sup>Paired *t* test.

## Discussion

This small retrospective study with 20 analyzed tumor lesions in five patients provides preliminary evidence for the absence of relevant *in vivo* receptor saturation effects regarding the targeted sst2 receptors in tumor lesions during PRRT with standard activities of  $^{177}\text{Lu}$ -octreotate. This observation is contrasted by highly significant saturation effects in normal (nontumor) tissue depicted by somatostatin receptor PET imaging.

Binding of labeled or unlabeled somatostatin analogues to the highly overexpressed membranous sst2 in NET triggers a fast and efficient internalization process of the ligand-receptor complex within 2.5 min [26]. In nuclear medicine, this mechanism results in very effective accumulation of intra-cellular radiolabeled peptides and permits successful tumor imaging and targeted radionuclide therapy [27-29]. The 'recycling' process of the internalized receptors to the plasma membrane is, on the other hand, relatively slow and may take several hours [26]. This results in saturation-like effects whenever infusion of radiolabeled sst2 ligands is preceded by application of labeled or unlabeled ligands and limits the amount of radiolabeled molecules and thus activity to be delivered into the tumor. The  $^{68}\text{Ga}$ -DOTATOC uptake in intra-therapeutic PET imaging directly after  $^{177}\text{Lu}$ -octreotate administration, i.e., 30 min after the beginning of the radiopeptide infusion, is mediated by the 'unsaturated' membranous sst2 binding the PET tracer compound; the extent of its uptake is probably not influenced by (if at all present) recently recycled receptors after  $^{177}\text{Lu}$ -octreotate infusion. This imaging approach may allow effective *in vivo* quantification of the (unbound and available) membranous receptor density during PRRT.

Few studies have reported the possible positive effects associated with the presence of high peptide amounts on the uptake of radiolabeled somatostatin analogues in tumor tissues [28,30-32]. A systematic investigation of the impact of peptide mass on the uptake of  $^{68}\text{Ga}$ -DOTATOC in NET revealed a saturable tracer accumulation in normal organs (spleen and liver) after the administration of 50  $\mu\text{g}$  of unlabeled octreotide [31]. In contrast to this, a saturation effect in the tumor tissue was observed only after preloading with considerably higher amounts of unlabeled octreotide (250 or 500  $\mu\text{g}$ ). The increase of selective uptake in tumor lesions after injection of 50  $\mu\text{g}$  octreotide in the same study moreover indicated potential up-regulation of tumor somatostatin receptor density by unlabeled octreotide [31]. Similar results have been observed after administration of long-acting somatostatin 14.5 to 11.4 days prior to PET/CT examination [30]. To date, however, radionuclides with high specific activity and relatively low amounts of peptide are suggested for the purpose of PRRT. Consequently, treatment with  $^{177}\text{Lu}$ -octreotate is performed with up to 7.4 GBq  $^{177}\text{Lu}$ -



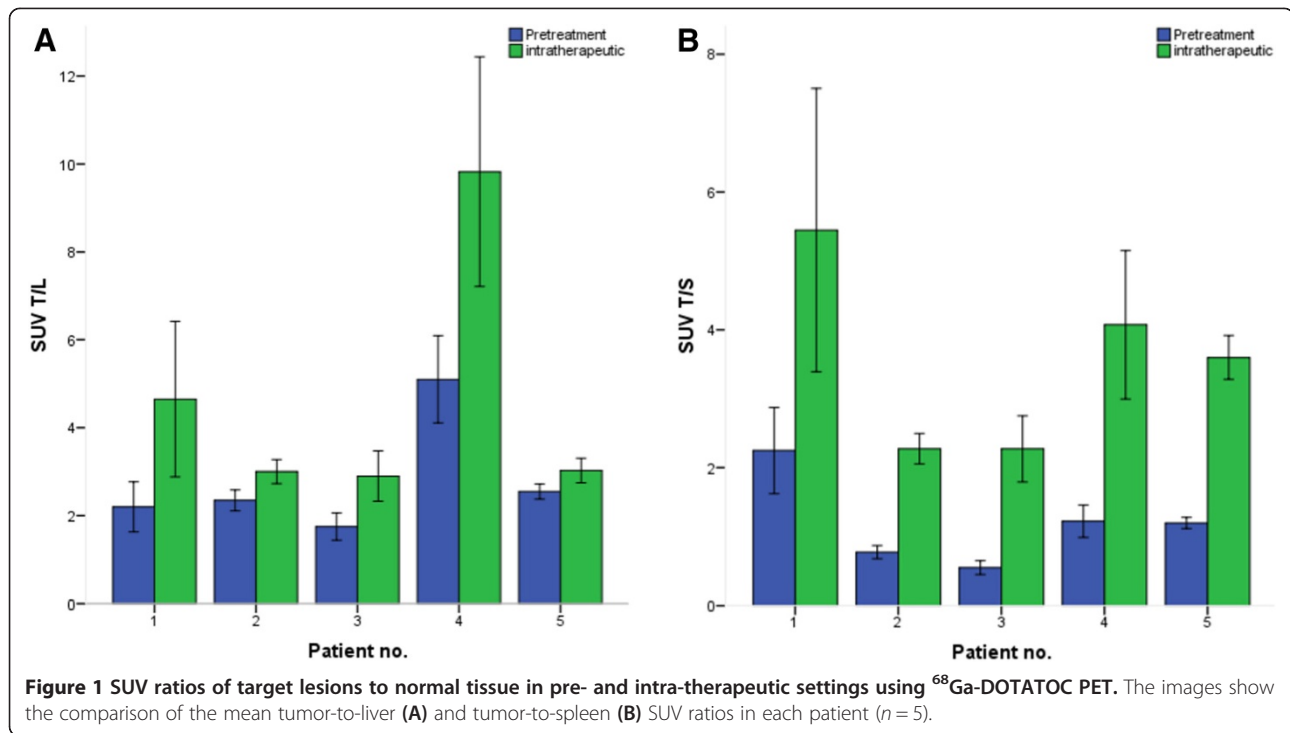

octreotate to restrict the peptide mass and avoid somatostatin saturation in tumor lesions. The results of our study confirm the absence of relevant receptor saturation in tumor lesions, while at the same time demonstrating a striking saturation in the spleen and liver, during standard treatment with 7.4 GBq  $^{177}\text{Lu}$ -octreotate; this finding may encourage dose escalation strategies, such as in patients with higher tumor disease burden.

Application of different somatostatin analogues, octreotide ( $^{68}\text{Ga}$ -DOTATOC) and octreotate ( $^{177}\text{Lu}$ -[DOTA<sup>0</sup>, Tyr<sup>3</sup>]octreotate), for imaging and treatment may be regarded as one limitation in this study. Considering the

predominant affinity of these somatostatin analogues for the same receptor subtype, the sst2, the receptor 'saturation' after treatment with  $^{177}\text{Lu}$ -octreotate may very well be determined using  $^{68}\text{Ga}$ -DOTATOC PET. The  $\text{SUV}_{\text{max}}$  values are in line with reported results of other authors on  $^{68}\text{Ga}$ -DOTATOC PET [33,34]. The main limitation of our study is the small population size ( $n = 5$ ), which obviously restricts the strength of our conclusions. However, the striking and highly significant increase of tumor-to-background ratios of  $^{68}\text{Ga}$ -DOTATOC uptake ( $\text{SUV}_{\text{T/L}}$  and  $\text{SUV}_{\text{T/S}}$ ) after  $^{177}\text{Lu}$ -octreotate administration with no significant change in the uptake intensity of



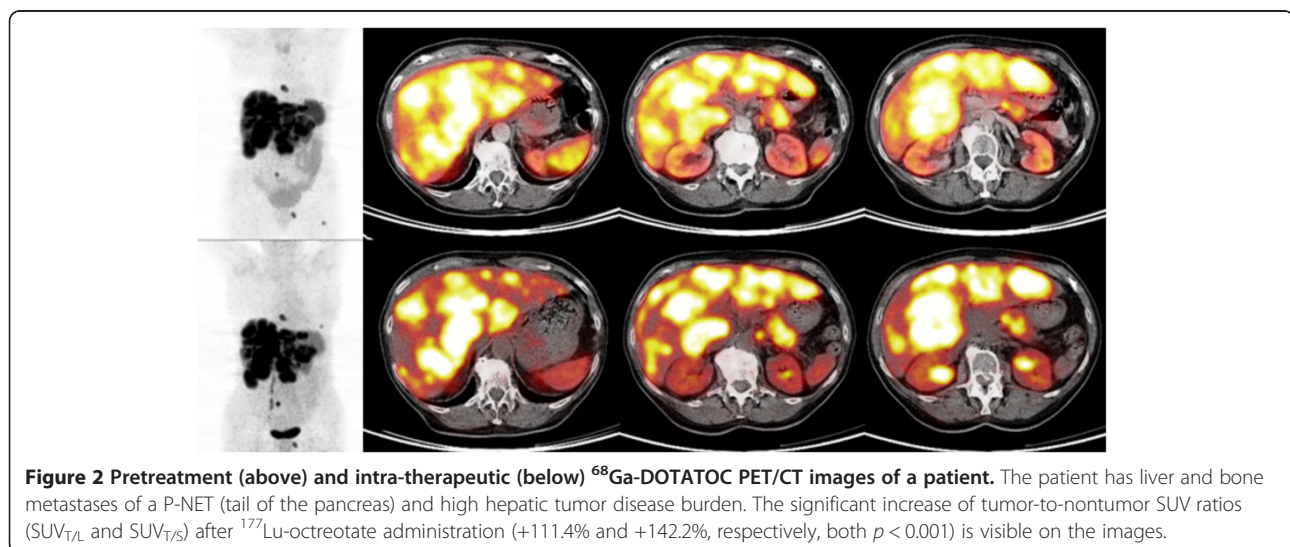

target lesions ( $n = 20$ ) clearly indicates receptor saturation of normal tissues with at the same time preserved receptor capacity of tumor lesions during standard treatment with 7.4 GBq  $^{177}\text{Lu}$ -octreotate.

## Conclusions

Derived from a small series of intra-individual comparison of pre- and intra-therapeutic somatostatin receptor PET imaging, there is no evidence for clinically relevant somatostatin receptor saturation of targeted tumor lesions. For PRRT with standard activities, the tumor receptor capacity of sst2 does not seem to be nearly reached in contrast to the obviously limited receptor-mediated radiolabeled peptide uptake capacity of normal tissue such as the liver and spleen. After being confirmed by larger series, this observation may have important implications for PRRT, in that (1) higher activities of  $^{177}\text{Lu}$ -octreotate (>7.4 GBq) might be considered whenever high tumor disease burden or clinical need for remission exceeds toxicity issues and (2) the amount of peptide used in standard preparations of  $^{177}\text{Lu}$ -octreotate is viewed as uncritical, i.e. attempts to reduce peptide mass by employing  $^{177}\text{Lu}$  of ultrahigh specific activity would appear nonbeneficial.

## Competing interests

The authors declare that they have no competing interests.

## Authors' contributions

AS drafted the manuscript and contributed to the data collection. JN contributed in the analysis and interpretation of the data and drafting of the manuscript. ASD collected the data and drafted the figures and tables. HJB participated in the design and coordination of the study. AS drafted the figures and tables and contributed in the collection of data and manuscript editing. SG contributed to the concept of the study and critical revision of the article. SE conceived of the study concept, interpreted the data, and determined the methodology and directions of manuscript drafting including discussion of results. All authors read and approved the final manuscript.

## Acknowledgements

We thank all coworkers of the Department of Nuclear Medicine involved in the diagnostic and therapeutic management of NET patients, especially the nurses of the therapy unit, without whom our work in this field and the numerous NET publications including the present one would not have been possible.

## Author details

<sup>1</sup>Department of Nuclear Medicine, University Hospital, Sigmund-Freud-Str. 25, Bonn 53105, Germany. <sup>2</sup>Department of Nuclear Medicine, University Hospital, Essen 45122, Germany.

Received: 18 September 2013 Accepted: 4 December 2013

Published: 26 December 2013

## References

1. Krenning EP, Kwekkeboom DJ, Bakker WH, Breeman WAP, Kooij PPM, Oei HY, van Hagen M, Postema PTE, de Jong M, Reubi JC, Visser TJ, Reijts AEM, Hofland LJ, Koper JW, Lamberts SWJ: **Somatostatin receptor scintigraphy with [111In-DTPA-D-Phe1]- and [123I-Tyr3]-octreotide: the Rotterdam experience with more than 1000 patients.** *Eur J Nucl Med* 1993, **20**(8):716–731.
2. Reubi JC, Schar JC, Waser B, Wenger S, Heppeler A, Schmitt JS, Mäcke HR: **Affinity profiles for human somatostatin receptor subtypes SST1-SST5 of**

- somatostatin radiotracers selected for scintigraphic and radiotherapeutic use. *Eur J Nucl Med* 2000, **27**(3):273–282.
3. Reubi JC: **Peptide receptors as molecular targets for cancer diagnosis and therapy.** *Endocr Rev* 2003, **24**(4):389–427.
4. Kwekkeboom DJ, Kam BL, van Essen M, Teunissen JJ, Van Eijck CH, Valkema R, de Jong M, de Herder WW, Krenning EP: **Somatostatin-receptor-based imaging and therapy of gastroenteropancreatic neuroendocrine tumors.** *Endocr Relat Cancer* 2010, **17**(1):R53–R73. doi:ERC-09-0078 10.1677/ERC-09-0078.
5. Kowalski J, Henze M, Schuhmacher J, Macke HR, Hofmann M, Haberkorn U: **Evaluation of positron emission tomography imaging using [68Ga]-DOTA-D-Phe(1)-Tyr(3)-Octreotide in comparison to [111In]-DTPAOC SPECT. First results in patients with neuroendocrine tumors.** *Mol Imaging Biol* 2003, **5**(1):42–48. doi:S1536163203000386.
6. Gabriel M, Decristoforo C, Kandler D, Dobrozemsky G, Heute D, Uprimny C, Kovacs P, Von Guggenberg E, Bale R, Virgolini IJ: **68Ga-DOTA-Tyr3-octreotide PET in neuroendocrine tumors: comparison with somatostatin receptor scintigraphy and CT.** *J Nucl Med* 2007, **48**(4):508–518. doi:48/4/508.
7. Ezziddin S, Lohmar J, Yong-Hing CJ, Sabet A, Ahmadzadehfar H, Kukuk G, Biersack HJ, Gohlke S, Reichmann K: **Does the pretherapeutic tumor SUV in 68Ga DOTATOC PET predict the absorbed dose of 177Lu octreotate?** *Clin Nucl Med* 2012, **37**(6):e141–e147. doi:10.1097/RLU.0b013e31823926e5 00003072-201206000-00030.
8. Imhof A, Brunner P, Marincek N, Briel M, Schindler C, Rasch H, Mäcke HR, Rochlitz C, Müller-Brand J, Walter MA: **Response, survival, and long-term toxicity after therapy with the radiolabeled somatostatin analogue [90Y-DOTA]-TOC in metastasized neuroendocrine cancers.** *J Clin Oncol* 2011, **29**(17):2416–2423. doi:JCO.2010.33.7873 10.1200/JCO.2010.33.7873.
9. Kwekkeboom DJ, De Herder WW, Van Eijck CH, Kam BL, Van Essen M, Teunissen JJ, Krenning EP: **Peptide receptor radionuclide therapy in patients with gastroenteropancreatic neuroendocrine tumors.** *Semin Nucl Med* 2010, **40**(2):78–88. doi:S0001-2998(09)00102-0 10.1053/j.semnuclmed.2009.10.004.
10. Ezziddin S, Opitz M, Attassi M, Biermann K, Sabet A, Gohlke S, Brockmann H, Willinek W, Wardelmann E, Biersack HJ, Ahmadzadehfar H: **Impact of the Ki-67 proliferation index on response to peptide receptor radionuclide therapy.** *Eur J Nucl Med Mol Imaging* 2011, **38**(3):459–466. doi:10.1007/s00259-010-1610-2.
11. Ezziddin S, Sabet A, Heinemann F, Yong Hing CJ, Ahmadzadehfar H, Gohlke S, Höller T, Willinek W, Boy C, Biersack HJ: **Response and long-term control of bone metastases after peptide receptor radionuclide therapy with (177)Lu-octreotate.** *J Nucl Med* 2011, **52**(8):1197–1203. doi:jnumed.111.090373 10.2967/jnumed.111.090373.
12. Kwekkeboom DJ, Bakker WH, Kam BL, Teunissen JJ, Kooij PP, de Herder WW, Feelders RA, van Eijck CH, de Jong M, Srinivasan A, Erion JL, Krenning EP: **Treatment of patients with gastro-entero-pancreatic (GEP) tumours with the novel radiolabelled somatostatin analogue [177Lu-DOTA(0), Tyr3] octreotate.** *Eur J Nucl Med Mol Imaging* 2003, **30**(3):417–422. doi:10.1007/s00259-002-1050-8.
13. Kwekkeboom DJ, Mueller Brand J, Paganelli G, Anthony LB, Pauwels S, Kvols LK, O'dorisio TM, Valkema R, Bodei L, Chinol M, Maecke HR, Krenning EP: **Overview of results of peptide receptor radionuclide therapy with 3 radiolabeled somatostatin analogs.** *J Nucl Med* 2005, **46**(Suppl 1):62S–66S. doi:46/1\_suppl/62S.
14. Sansovini M, Severi S, Ambrosetti A, Monti M, Nanni O, Sarnelli A, Bodei L, Garaboldi L, Bartolomei M, Paganelli G: **Treatment with the radiolabelled somatostatin analog Lu-DOTATATE for advanced pancreatic neuroendocrine tumors.** *Neuroendocrinology* 2013, **97**(4):347–354. doi:000348394 10.1159/000348394.
15. Bodei L, Cremonesi M, Grana CM, Fazio N, Iodice S, Baio SM, Bartolomei M, Lombardo D, Ferrari ME, Sansovini M, Chinol M, Paganelli G: **Peptide receptor radionuclide therapy with (1)(7)(7)Lu-DOTATATE: the IEO phase I-II study.** *Eur J Nucl Med Mol Imaging* 2011, **38**(12):2125–2135. doi:10.1007/s00259-011-1902-1.
16. Breeman WA, Kwekkeboom DJ, Kooij PP, Bakker WH, Hofland LJ, Visser TJ, Ensing GJ, Lamberts SW, Krenning EP: **Effect of dose and specific activity on tissue distribution of indium-111-pentetreotide in rats.** *J Nucl Med* 1995, **36**(4):623–627.
17. Cascato R, Schulz S, Waser B, Eltschinger V, Rivier JE, Wester HJ, Culler M, Ginj M, Liu Q, Schonbrunn A, Reubi JC: **Internalization of sst2, sst3, and sst5 receptors: effects of somatostatin agonists and antagonists.** *J Nucl Med* 2006, **47**(3):502–511. doi:47/3/502.

18. Lesche S, Lehmann D, Nagel F, Schmid HA, Schulz S: **Differential effects of octreotide and pasireotide on somatostatin receptor internalization and trafficking in vitro.** *J Clin Endocrinol Metab* 2009, **94**(2):654–661. doi:jc.2008-1919 10.1210/jc.2008-1919.
19. Forrer F, Valkema R, Kwekkeboom DJ, De Jong M, Krenning EP: **Neuroendocrine tumors. Peptide receptor radionuclide therapy.** *Best Pract Res Clin Endocrinol Metab* 2007, **21**(1):111–129. doi:S1521-690X(07)00008-5 10.1016/j.beem.2007.01.007.
20. Kwekkeboom DJ, Krenning EP, Lebtahi R, Komminoth P, Kos Kudla B, de Herder WW, Plöckinger U, Mallorca Consensus Conference participants; European Neuroendocrine Tumor Society: **ENETS Consensus Guidelines for the Standards of Care in Neuroendocrine Tumors: peptide receptor radionuclide therapy with radiolabeled somatostatin analogs.** *Neuroendocrinology* 2009, **90**(2):220–226. doi:000225951 10.1159/000225951.
21. Zaknun JJ, Bodei L, Mueller-Brand J, Pavel ME, Baum RP, Horsch D, O'Doriso MS, O'Doriso TM, Howe JR, Cremonesi M, Kwekkeboom DJ: **The joint IAEA, EANM, and SNMMI practical guidance on peptide receptor radionuclide therapy (PRRT) in neuroendocrine tumours.** *Eur J Nucl Med Mol Imaging* 2013, **40**(5):800–816. doi:10.1007/s00259-012-2330-6.
22. Breeman WA, De Jong M, Visser TJ, Erion JL, Krenning EP: **Optimising conditions for radiolabelling of DOTA-peptides with <sup>90</sup>Y, <sup>111</sup>In and <sup>177</sup>Lu at high specific activities.** *Eur J Nucl Med Mol Imaging* 2003, **30**(6):917–920. doi:10.1007/s00259-003-1142-0.
23. Breeman WA, van der Wansem K, Bernard BF, van Gameren A, Erion JL, Visser TJ, Krenning EP, de Jong M: **The addition of DTPA to [<sup>177</sup>Lu-DOTA<sub>0</sub>, Tyr<sup>3</sup>]octreotate prior to administration reduces rat skeleton uptake of radioactivity.** *Eur J Nucl Med Mol Imaging* 2003, **30**(2):312–315. doi:10.1007/s00259-002-1054-4.
24. Kwekkeboom DJ, Teunissen JJ, Bakker WH, Kooij PP, De Herder WW, Feelders RA, van Eijck CH, Esser JP, Kam BL, Krenning EP: **Radiolabeled somatostatin analog [<sup>177</sup>Lu-DOTA<sub>0</sub>, Tyr<sup>3</sup>]octreotate in patients with endocrine gastroenteropancreatic tumors.** *J Clin Oncol* 2005, **23**(12):2754–2762. doi:23/12/2754 10.1200/JCO.2005.08.066.
25. Zhernosekov KP, Filosofov DV, Baum RP, Aschoff P, Bihl H, Razbash AA, Jahn M, Jennewein M, Rösch F: **Processing of generator-produced <sup>68</sup>Ga for medical application.** *J Nucl Med* 2007, **48**(10):1741–1748. doi:jnumed.107.040378 10.2967/jnumed.107.040378.
26. Waser B, Tamma ML, Cescato R, Maecke HR, Reubi JC: **Highly efficient in vivo agonist-induced internalization of sst<sub>2</sub> receptors in somatostatin target tissues.** *J Nucl Med* 2009, **50**(6):936–941. doi:jnumed.108.061457 10.2967/jnumed.108.061457.
27. Wild D, Macke HR, Waser B, Reubi JC, Ginj M, Rasch H, Müller-Brand J, Hofmann M: **<sup>68</sup>Ga-DOTANOC: a first compound for PET imaging with high affinity for somatostatin receptor subtypes 2 and 5.** *Eur J Nucl Med Mol Imaging* 2005, **32**(6):724. doi:10.1007/s00259-004-1697-4.
28. Reubi JC, Waser B, Cescato R, Gloor B, Stettler C, Christ E: **Internalized somatostatin receptor subtype 2 in neuroendocrine tumors of octreotide-treated patients.** *J Clin Endocrinol Metab* 2010, **95**(5):2343–2350. doi:jc.2009-2487 10.1210/jc.2009-2487.
29. Sharif N, Gendron L, Wowchuk J, Sarret P, Mazella J, Beaudet A, Stroh T: **Coexpression of somatostatin receptor subtype 5 affects internalization and trafficking of somatostatin receptor subtype 2.** *Endocrinology* 2007, **148**(5):2095–2105. doi:en.2006-1266 10.1210/en.2006-1266.
30. Haug AR, Rominger A, Mustafa M, Auernhammer C, Goke B, Schmidt GP, Wängler B, Cumming P, Bartenstein P, Hacker M: **Treatment with octreotide does not reduce tumor uptake of (<sup>68</sup>Ga)-DOTATATE as measured by PET/CT in patients with neuroendocrine tumors.** *J Nucl Med* 2011, **52**(11):1679–1683. doi:jnumed.111.089276 10.2967/jnumed.111.089276.
31. Velikyan I, Sundin A, Eriksson B, Lundqvist H, Sorensen J, Bergström M, Långström B: **In vivo binding of [<sup>68</sup>Ga]-DOTATOC to somatostatin receptors in neuroendocrine tumours—impact of peptide mass.** *Nucl Med Biol* 2010, **37**(3):265–275. doi:S0969-8051(09)00288-1 10.1016/j.nucmedbio.2009.11.008.
32. Dorr U, Rath U, Sautter-Bihl ML, Guzman G, Bach D, Adrian HJ, Bihl H: **Improved visualization of carcinoid liver metastases by indium-111 pentetrotide scintigraphy following treatment with cold somatostatin analogue.** *Eur J Nucl Med* 1993, **20**(5):431–433.
33. Kroiss A, Putzer D, Uprimny C, Decristoforo C, Gabriel M, Santner W, Kranewitter C, Warwitz B, Waitz D, Kendler D, Virgolini IJ: **Functional imaging in pheochromocytoma and neuroblastoma with <sup>68</sup>Ga-DOTA-Tyr<sup>3</sup>-octreotide positron emission tomography and <sup>123</sup>I-metaiodobenzylguanidine: a clarification.** *Eur J Nucl Med Mol Imaging* 2012, **39**(3):543. doi:10.1007/s00259-011-1962-2.
34. Boy C, Heusner TA, Poeppel TD, Redmann-Bischofs A, Unger N, Jentzen W, Brandau W, Mann K, Antoch G, Bockisch A, Petersenn S: **<sup>68</sup>Ga-DOTATOC PET/CT and somatostatin receptor (sst1-sst5) expression in normal human tissue: correlation of sst2 mRNA and SUVmax.** *Eur J Nucl Med Mol Imaging* 2011, **38**(7):1224–1236. doi:10.1007/s00259-011-1760-x.

doi:10.1186/2191-219X-3-82

**Cite this article as:** Sabet et al.: Does PRRT with standard activities of <sup>177</sup>Lu-octreotate really achieve relevant somatostatin receptor saturation in target tumor lesions?: insights from intra-therapeutic receptor imaging in patients with metastatic gastroenteropancreatic neuroendocrine tumors. *EJNMMI Research* 2013 **3**:82.

**Submit your manuscript to a SpringerOpen® journal and benefit from:**

- Convenient online submission
- Rigorous peer review
- Immediate publication on acceptance
- Open access: articles freely available online
- High visibility within the field
- Retaining the copyright to your article

Submit your next manuscript at ► [springeropen.com](http://springeropen.com)